







Leukocytoclastic Vasculitis

Pearls

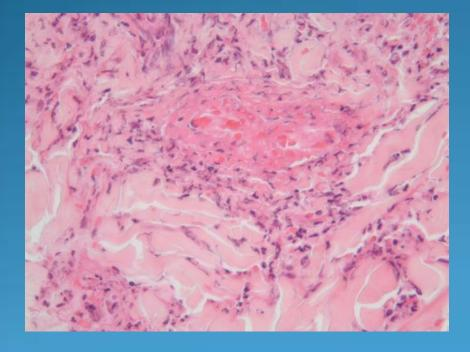

 Red fibrin ring around superficial vessels (fibrinoid necrosis)

 Neutrophils and nuclear dust

May have extravasated rbcs